

Research Journal of Pharmaceutical, Biological and Chemical Sciences

PET/CT imaging of melanoma lymph node metastases in BALB/c mouse.

Esko Veraejaenkorva^{1*}, Helena Virtanen², Heidi Liljenbaeck^{2,3}, Anne Roivainen^{2,3}, and Veli-Matti Kaehaeri⁴.

ABSTRACT

Malignant melanoma primarily metastases to the closest lymph node. Therefore the Sentinel node biopsy (SNB) has become an essential element in the tumour node metastasis stating of cutaneous melanoma. The five year prognosis decreases dramatically if lymph node metastases are discovered compared to patients with disease free sentinel nodes: from 90% to 50-60% respectively. Therefore it is important to develop an experimental mouse model of a lymph node metastatic malignant melanoma that could serve as an instrument in the search for better treatments methods. Mouse melanoma cells were injected subcutaneously into the back of a four weeks old male BALB/c mouse. The mice were PET/CT imaged on day 5 and on day 11 after the inoculation of cancer cells. [18F]FDG PET/CT allowed visualisation and semi-quantification of metabolic activity of both the primary tumour and lymph node metastases (LN). Especially the growth of ipsilateral LN was well demonstrated, also by CT based volume. Dedicated small animal PET/CT provides a non-invasive method to study lymph node metastatic melanoma in mice. This technology can be used to test a variety of potent molecules with anti-melanoma effect.

Keywords: melanoma, mice, PET/CT, lymph node, metastases.

¹Department of Plastic and General Surgery, Turku University Hospital and University of Turku, Turku, Finland

²Turku PET Centre, Turku University Hospital and University of Turku, Turku, Finland

³Turku Center for Disease Modelling, University of Turku, Turku, Finland

⁴Department of Dermatology, Turku University Hospital and University of Turku, Turku, Finland

^{*}Corresponding author



INTRODUCTION

Malignant melanoma primarily metastases to the closest lymph node. Therefore the Sentinel node biopsy (SNB) has become an essential element in the tumour node metastasis stating of cutaneous melanoma [1]. The five year prognosis decreases dramatically if lymph node metastases are discovered compared to patients with disease free sentinel nodes: from 90% to 50-60% respectively [2]. Since it has not been able to develop a standardized treatment protocol for metastatic melanoma [3], it is important to develop an experimental mouse model of a lymph node metastatic malignant melanoma that could serve as an instrument in the search for better treatments methods.

Positron emission tomography/computed tomography (PET/CT) with glucose analog 2-[¹⁸F]-fluoro-2-deoxy-*D*-glucose ([¹⁸F]FDG) has been successfully used since 1991 in the detection of metastasis in the initial stating of malignant melanoma, especially stages III and IV [4-5]. Here we report [¹⁸F]FDG PET/CT detection of melanoma metastases in mouse lymph nodes.

MATERIALS AND METHODS

Figure 1. CT based volume

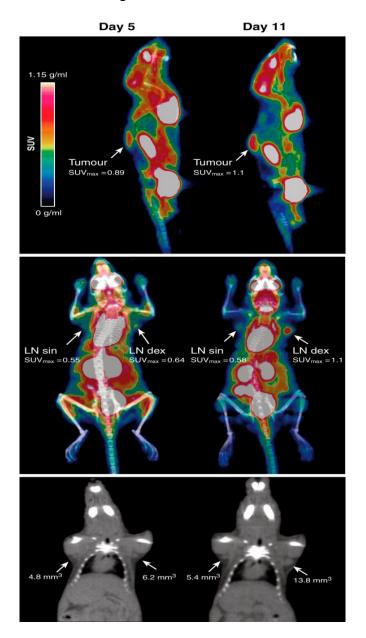

2016



Two million mouse melanoma cells (B16F1; ATCC-LGC Standards, London, UK) were injected subcutaneously into the back of a four weeks old male BALB/c mouse (The Jackson Laboratory, Bar Harbor, ME, USA). The mice were PET/CT imaged on day 5 and on day 11 after the inoculation of cancer cells. Mouse, fasted for 4 hours, was anesthetised with isoflurane and intravenously injected with 5 MBg of [18F]FDG. PET imaging for 20 minutes was performed at 60 minutes post injection using an Inveon Multimodality scanner (Siemens Medical Solutions, Knoxville, TN) and reconstructed with attenuation correction using maximum a posteriori algorithm in conjunction with an ordered-subsets expectation maximisation 3D algorithm. CT was performed for anatomical reference. Reconstructed [18F] FDG PET images were normalized to standardized (SUV) images by imgsuv 0.1.0 program (Turku PET http://www.turkupetcentre.net/software/list.php). Semi-quantitative analysis of [18F]FDG uptake was performed by drawing volume of interest (VOI) in the tumour and lymph nodes (LN) by using IRW software (Siemens). Maximum SUV (SUV_{max}) values were used for comparison. Tumours were not accurately visualized by CT, therefore only volumes of LNs were generated by summation of voxels within the tomographic planes.

CONCLUSION

[¹⁸F]FDG PET/CT allowed visualisation and semi-quantification of metabolic activity of both the primary tumour and lymph node metastases (LN). Especially the growth of ipsilateral LN was well demonstrated, also by CT based volume (Fig. 1).

Dedicated small animal PET/CT provides a non-invasive method to study lymph node metastatic melanoma in mice . This technology can be used to test a variety of potent molecules with anti-melanoma effect.

REFERENCES

- [1] Garbe C, Peris K, Hauschild A, Saiag P, Middleton M, Spatz A, Grob J-J, Malvehy J, Newton-Bishop J, Stratigos A, Pehamberger H, Eggermont A. Diagnosis and treatment of melanoma: European consensus-based interdisciplaniry guidline. Eur J Cancer 2010, 270-283.
- [2] Balch CM, Buzaid AC, Soong S-J, Atkins MB, Cascinelli N, Coit DG, Fleming ID, Gershenwald JE, Houghton Jr A, Kirkwood JM, McMasters KM, Mihm MF, Morton DL, Reintgen DS, Ross MR, Sober A, Thompson JA, Thompson JF. Final Version of the American Joint Committee on Cancer Staging System for Cutaneous Melanoma. J of Clin Oncol 2001, Vol 19, No. 16, 3635-3548.
- [3] Shah GD, Chapman PB. Adjuvant therapy of melanoma. Cancer J 2007 Vol 13, No 3, 217-222.
- [4] Krug B, Crott R, Lonneux M, Baurain J-F, Pirson A-S, Vander Bourght T. Role of PET in the initial stating of cutaneous malignant melanoma: systematic review. Radiology, 2008, vol 249, no. 3, 836-844.
- [5] Friedman KP, Wahl RL. Clinical Use of Positron Emission Tomography in the management of cutaneous melanoma. Semin Nucl Med 2004, 34, 242-253.